

Journal of Advances in Medicine and Medical Research

Volume 36, Issue 1, Page 71-81, 2024; Article no.JAMMR.112274 ISSN: 2456-8899, NLM ID: 101711724 (Past name: British Journal of Medicine and Medical Research, Past ISSN: 2231-0614, NLM ID: 101570965)

Advancements in Endodontic Restoration: A Comprehensive Review of Pre and Post Treatment Techniques

B. S. Keshava Prasad ^{a++*} and Kuchimanchi Sneha Aishwarya ^{a#}

^a Department of Conservative Dentistry and Endodontics, DAPM RV Dental College, Bangalore, India.

Authors' contributions

This work was carried out in collaboration between both authors. Both authors read and approved the final manuscript.

Article Information

DOI: 10.9734/JAMMR/2024/v36i15352

Open Peer Review History:

This journal follows the Advanced Open Peer Review policy. Identity of the Reviewers, Editor(s) and additional Reviewers, peer review comments, different versions of the manuscript, comments of the editors, etc are available here: https://www.sdiarticle5.com/review-history/112274

Review Article

Received: 23/11/2023 Accepted: 27/01/2024 Published: 31/01/2024

ABSTRACT

Endodontic treatments are made much more difficult by the fact that teeth that need them frequently have damaged structures. For these teeth, pre-endodontic restoration is therefore an important strategy that dentists should take into account. Compared to a typical tooth restoration, an endodontic treatment necessitates a more sophisticated restoration because of things like significant cavities, post-treatment root canal dentin, and even the patient's financial situation. It is the dentist's responsibility to repair the tooth and return its shape, functionality, and aesthetics. According to reports, restoration failure—rather than the endodontic treatment itself—is the main reason why endodontic treatments fail. Consequently, the effectiveness of endodontic therapy depends critically on a suitable post-endodontic restoration. Thus the aim of the present paper summarizes on different pre and post endodontic restorative techniques based on the requirement of the case.

⁺⁺ Professor and Head of the Department;

[#] Post Graduate;

^{*}Corresponding author: E-mail:keshavprasad72@gmail.com;

J. Adv. Med. Med. Res., vol. 36, no. 1, pp. 71-81, 2024

Keywords: endodontic treatment; restoration; crowns; composite.

1. INTRODUCTION

Maintaining an aseptic root canal system or disinfecting it if it has already been infected are the goals of endodontic treatment, which aims to prevent or treat apical periodontitis. Isolating the subject tooth with a rubber dam is deemed necessary because it stops saliva and oral bacteria from entering the mouth, avoids ingestion and inhalation of equipment, and stops irrigation solutions from seeping into the mouth [1]. Teeth that need endodontic treatment frequently have damaged structures as a result of root resorption, caries, or trauma. This makes Endodontic operations further complicated by the minimal amount of retained tooth tissue[2]. Endodontically treated teeth are at a higher risk of fracture as compared to vital teeth as root canal treatment leads to weakening of tooth structure as a result of changes in tooth architecture, changes in properties of dentin and changes in proprioception [3].

2. PRE ENDODONTIC RESTORATIONS

For compromised teeth, taking into account preendodontic restoration prior to beginning endodontic therapy is beneficial since this method:

- i. Makes room for irrigation solutions to continue functioning for a longer period of time; [4].
- ii. Simplifies ideal rubber dam isolation for the ensuing endodontic visits [5].
- iii. Facilitates efficient inter-appointment temporary closure to stop intracanal medication seepage, gingival ingrowth into the cavity, and bacterial microleakage [6].
- iv. Prevents fractures of the compromised tooth structure, preserving repeatable reference points [7].
- v. Enhances patient acceptance by improving aesthetics during the endodontic treatment phase.
- vi. Facilitates post-endodontic restoration.

Traditional non-adhesive pre-endodontic restoration techniques, like amalgam core buildup, copper bands, or temporary crowns, may still be helpful for some clinicians when used appropriately, but they have a number of drawbacks that, when combined with the advancement of adhesive techniques, have reduced their practical value [8,9].

3. NON-ADHESIVE TECHNIQUES OF PRE-ENDODONTIC RESTORATION [2]

3.1 Amalgam core build-up

3.1.1 Advantages

- 1. Durable with long track record for restoring badly broken down teeth
- 2.May be useful for clinical situations where bonding is unpredictable

3.1.2 Disadvantages

- 1. Amalgam is being phased out
- 2. Mechanical retention is required; this often necessitates additional tooth tissue removal or use of dentine pins
- 3. Endodontic treatment needs to be delayed due to the setting properties of amalgam
- 4. Amalgam particles may block root canal system
- 5. Aesthetics

4. COPPER/ORTHODONTIC BANDS WITH TEMPORARY CEMENTS

4.1 Advantages

1.May increase fracture resistance of compromised teeth

4.2 Disadvantages

- 1. Periodontal complications due to poor marginal adaptation and impaired oral hygiene
- 2. Suboptimal contours and occlusion
- 3. Risk of dislodgement
- 4. Root canal blockage by cement particles
- 5. Aesthetics and patient comfort

5. TEMPORARY CROWN

5.1 Advantages

1. Restoration of occlusion and aesthetics

5.2 Disadvantages

- 1. Sufficient residual tooth tissue required to retain a crown
- 2. Risk of dislodgement
- 3. Compromised visibility

4. Potential patency impairment by cement particles

6. MODERN CONCEPTS OF PRE ENDODONTIC RESTORATIONS

Teeth having at least a partial ferrule and cavity margins that allow moisture control without encroaching on the Supracrestal tissue attachment(STA) should be restored using a preendodontic procedure .Even if the final coronal restoration wasn't completed right away, there would still be a considerable chance that the tooth would stay in the mouth if its supporting structures were restored prior starting endodontic therapy [10,11]. As a temporary or poorly sealed coronal restoration can lead to tooth reinfection [12]. because of the sealing material's lack of adherence and incompatibility with the dental structure, this could additionally decrease the need for endodontic retreatment. The sections that follow provide an overview of contemporary techniques that use substances that can adhere to dental tissue [2].

6.1 Cervical Margin Relocation

Dietschi and Spreafico initially defined "cervical margin relocation" (CMR) as the use of resin composite to move a deep cervical margin to a supragingival position. This method has also been referred to as "proximal box elevation" or "deep margin elevation" by other researchers. When an adhesive ultimate repair is envisaged, this method is highly recommended. The primary drawback of CMR is the requirement for an

acceptable margin seal with a well-fitting matrix under rubber dam isolation, which is often unachievable. particularly for subgingival margins. Furthermore, enough coronal walls ought to be left over to maintain the matrix. Cervical marginal elevation can be done either by the use of flowable or packable composite, but marginal integrity concerns are of concern with the use of packabale composite [13] (Fig. 1).

6.2 Doughnut Technique

Using an appropriate barrier (cotton pellet, thermoplastic gutta-percha, liquid dam) to prevent root canal orifice blockage, the so-called "doughnut" approach entails circumferential build-up of the cavity walls. Various methods could be taken into account when planning a non-adhesive final restoration (for like as a traditional crown); for instance, in teeth with some walls missing as well as a big volume of Under the dentine's periphery. these circumstances, matrix stability is typically not achievable, or two steps (free-hand work is followed by secondary positioning of matrix) [14]. Pre-endodontic core augmentations might be utilized. Benefits include a comparatively easy application process and the preservation of root canal system access, which guards against issues with canal location and patency.

Marginal adaptation and overhang management raise concerns, particularly when implemented haphazardly [15]. (Fig. 2).

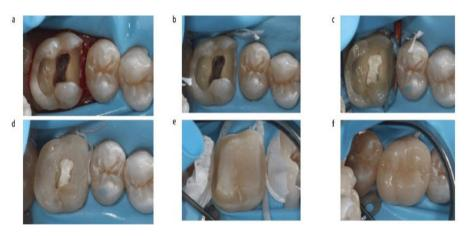

Fig. 1. Cervical margin relocation (CMR): from pre-endodontic to post-endodontic restoration.
a) Non-vital upper right first molar after removal of caries and previous restorations.
b) Isolation and c) mesial CMR with sectional matrix.
d) Pre-endodontic restoration (including cusp reduction) completed.
e) Preparation for adhesive restoration after completion of endodontic treatment.
f) Ceramic onlay after adhesive cementation

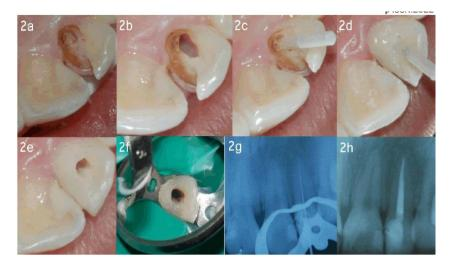

Fig. 2. Donut technique pre endo bulid up using composite in a carious exposed lateral incisor

6.3 Canal Projection

This method has been demonstrated using the specialized Projector Endodontic Instrument Guidance System (PEIGS; CJM Engineering, USA), which maintains canal patency by sliding a tapered plastic device onto an endodontic instrument. This procedure, which is an alternative to the previous one, entails core buildup together with the projection of root canal orifices from the pulp chamber floor to the cavosurface. Better visualisation and straight-line access to the canals are made possible by canal which also allows projection. for canal individualisation in situations where canal outlets are close together on the chamber floor, correction of misdirected access cavities, improved hydraulic condensation of obturation materials, and sufficient sealing and reinforcing of the chamber floor or perforation repair materials. One significant disadvantage in comparison to the "doughnut" could be the lengthier process required for both the build-up and the temporary closure of each projected canal as a distinct cavity in between endodontic visits [16]. (Fig. 3).

In several clinical scenarios, restorative procedures may be restricted particularly in cases where:

- Ferrule effect needs to be improved;
- STA violation is anticipated;

• Isolation of the cavity is not feasible (e.g., gingival ingrowth into cavity).

In these situations, methods that make tooth tissue visible may be used, either by itself or in

conjunction with a restorative build-up. These include:

6.4 Surgical Crown Lengthening

In order to expose more tooth tissue in teeth with structural compromise, this method uses either an apically positioned flap (APF) (with or without osseous excision) or a fapless gingivectomy technique.

In general, gingivectomy has less morbidity after surgery than flap surgery (≥ 3 mm). It is recommended when there is sufficient keratinized tissue width (≥ 3 mm) and no expected STA violation. (Fig.4).

6.5 Orthodontic Extrusion

Orthodontic extrusion is generally favored over Surgical crown lengthening (SCL), especially in the aesthetic zone, due to its conservative nature, ability to prevent bone resection, and ability to preserve the root contours and periodontal integrity of the treated and neighboring teeth. Additionally, it is highly recommended for patients whose medical condition makes surgical approaches impracticable [17]. When used under lowintensity forces (slow extrusion), this technique causes coronal migration of the supporting bone and soft tissues. This can be advantageous in some situations (angular bony defects, lack of keratinized tissues), but it can also result in aesthetic issues that need to be corrected However, coupled surgically. supracrestal fibrotomy during the extrusion stage can prevent this [18]. (Fig. 5).

6.6 Surgical Extrusion

With or without rotation, surgical extrusion entails the deliberate coronal displacement of the residual tooth structure within the socket. Using rotation can increase cervical width and prevent undesired black triangles caused by the decreased root diameter of extruded teeth. It can also shift subgingival fracture lines to a more advantageous position, reducing the amount of extrusion needed [19,20].

While this method is often not suitable for molars, in contrast to orthodontic extrusion, it is said to have similar outcomes in terms of periodontal healing, minimal bone loss and resorption of the roots [21]. (Fig.6).

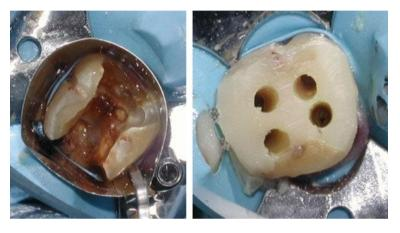

Fig. 3. Canal projection technique for pre endodontic build up of severely damaged molar

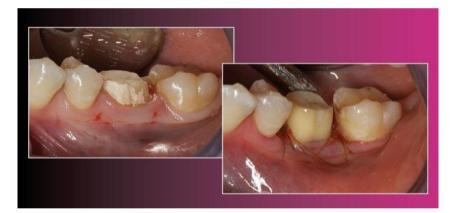

Fig. 4. Surgical crown lengthening of a molar

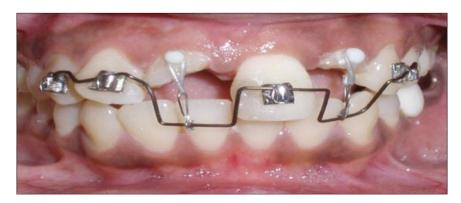

Fig. 5. Orthodontic extrusion of laterals using stainless steel braces and resin tags

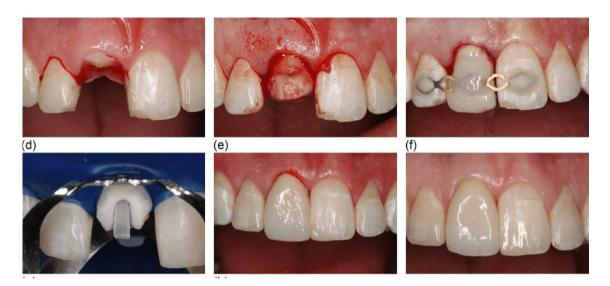

Fig. 6. Surgical extrusion of central incisor followed by root canal treatment and crown placement

7. POST ENDODONTIC RESTORATIONS

The quality and amount of remaining tooth structure should be taken into account while determining the optimum restorative approach for each individual patient, as excessive restorations cause the remaining tooth structure to be destroyed. Different post endodontic restorations are classified based on the cuspal coverage, type of the material used and aesthetics.

The development of endocrowns, zirconia post and core, and crownlays—which combine the intra-radicular post, the core, and the crown into a single component to create a monoblock effect—is a recent breakthrough [22].

7.1 Classification of Post Endodontic Restorations

- a. Class 1: No post- Composite core build up
- b.Class 2: fibre post
- c. Class 3: crown lengthenin or surgical extrusion as pre restorative procedue
- d. Class 4: gold cast post
- e.Class 5: extraction.

7.2 Based on Cuspal Coverage

a)onlays where at least one cusp is coveredb)inlays where no cusp is coveredc)overlays where all the cusps are covered.

Important factor considered for post endo restoration.

7.3 Ferrule Effect

A crucial element influencing the fracture resistance of endodontically treated teeth replaced with complete crowns is the amount of coronal dentin that remains following postplacement preparation. It is believed that a 2 mm margin of healthy dentin will suffice to create the ferrule effect, which guards the root from gingival edge fractures. In order to reduce the stress in the post and between adhesive surfaces, the appropriate ferrule effect can lower the stress concentration within the tooth structure. Unfortunately, severe caries or coronal fractures may make it impossible to get a complete splint ferrule in clinical practice . To achieve this height in these situations, orthodontic extrusion or clinical crown lengthening surgery are advised [23]. (Fig. 7).

7.4 Cast Post and Core

Custom-cast posts and cores consisting of base metal alloys, gold, silver, and palladium have been utilized in the past. Non-metal posts have been introduced recently, including zirconia, carbon fiber, glass fiber, and fiber-reinforced composites [23]. Lately, PEEK (polyether ether ketone) has been utilized, encompassing glass fiber reinforced (GFR)-PEEK, carbon fiber reinforced (CFR)-PEEK, and PEKK (polvether ketone-ketone). These metal-free posts are less costly, take less time to complete, and in certain cases are less invasive than customized posts and cores. They also have advantages including biocompatibility, corrosion resistance, and

mechanical qualities comparable to a natural tooth [24]. (Fig.8).

7.5 Endocrowns

The endocrown idea, which is similar to the traditional post and core, enhances retention by adding a pulp chamber extension without the need for root canal therapy. This design offers alternatives for teeth with calcified, short, or dilacerated root canals in addition to a technique for correctly sealing and restoring endodontically treated teeth. Following endodontic therapy, the pulp chamber should typically be adequately sealed and leveled using flowable composite or glass ionomer cement. The use of rigid filler materials in the pulp chamber when an endocrown restoration is intended should be avoided. Furthermore, between 6° and 12° of

divergence should be prepared for the pulp chamber's axial walls. For anterior teeth, the pulp chamber extension should range from 3 to 6 mm, depending on the restorative material that will be utilized [25].

The accessible substrate is ONE parameter that the endocrown preparation can change. The ferrule, which is visible in traditional complete crowns, functions as the restoration's "bracing mechanism" around the cervical tooth structure. On the other hand, it may reduce the amount of enamel that is accessible at the edge, which is crucial for the endocrown to properly connect. Because its retention mostly depends on the adhesive cementation, the preparation of an endocrown differs from that of a whole crown [26]. (Fig. 9).

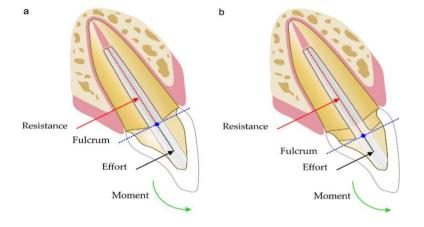

Fig. 7. The diagram shows how the ferrule lowers the stress on the framework and the lever arm. (a) Dental restoration using a post devoid of a ferrule. One can observe that the lever arm is farther from the fulcrum; (b) a tooth with a ferrule that has been fixed with a post. The distance to the lever arm (fretted line) is shortened by the fulcrum's location on the ferrule



Fig. 8. Different custom posts ranging from cast metal to zirconium posts

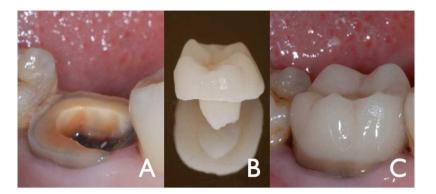

Fig. 9. Endocrown for a severely damaged molar

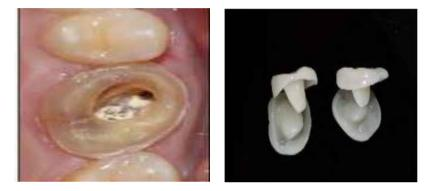

Fig. 10. Crownlay preparation and fabricated crownlay

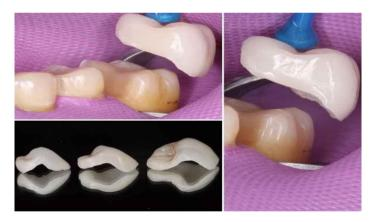

Fig. 11. Vonlay pereparation and vonlay on molar

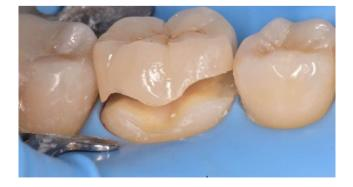

Fig. 12. Lithium disilicate overlays on molar

The dental substrate should be bonded using an appropriate adhesive technique, and the enamel tissue should be protected. Furthermore, the restoration's surface treatments ought to be carried out in accordance with the restorative material that was employed. As materials for endocrown fabrication, CAD/CAM blocks of resin composite, hybrid ceramic, leucite, lithium disilicate based ceramics, and zirconia were examined.

7.6 Crownlays

A crownlay which is a variant of an endocrown is a hybrid dental restoration often placed over an endodontically treated tooth that is more conservative than a conventional full coverage crown, but less conservative than a normal onlay.

Crownlays make use of the additional surface area provided in the pulp chamber after root canal therapy to extend additional restorative material on the underside of the restoration into the hollowed-out pulp after the procedure. This reduces the amount of tooth reduction required on the external walls. More of the tooth's healthy, natural structure is preserved when a crownlay is used than would be possible otherwise. They are easy to prepare and require less chairside time with good aesthetics. Eshetically they work on monoblock phenomenon. (Fig. 10).

7.7 Vonlays (Fig. 11)

Dr. Ronald E. Goldstein suggested the "Vonlay" or "Veener-lay" design. In the premolar region, where there is enough enamel to form a bond, vonlay is a combination of an onlay and an expanded buccal veneer surface. Although this restorative approach offers the same structural benefits as a full coverage crown, it involves a far less intrusive preparation. The components of an and veneer together improve onlay the maintained tooth structure's longevity and aesthetics at the same time [27].

7.8 Overlay

Dental overlays, sometimes known as "threequarter crowns" or "lab made fillings," are a less common type of dental restoration that lie between a traditional filling and a full coverage dental crown made in a lab. The main advantage of having an onlay made is that it provides a middle-of-the-road approach to repairing the damaged area without covering the entire tooth; it is essentially a partial crown that bonds over the damaged area to rebuild it without sacrificing the risk of stability during everyday wear [28]. (Fig.12).

8. DISCUSSION

From the conventional metal posts and cores to fiber posts and cores to partial coverage restorations that adhere to the structure of the tooth post endodontic treatments have undergone an evolution. Fixed dental prostheses fall into two main categories: the more traditional category, known as conventional restorations, which rely on mechanical or frictional retention, and the more modern category, known as minimally invasive MI or adhesive restorations. which rely on adhesives. While MI restorations are made exclusively of aesthetic materials, conventional restorations can be made of nonesthetic or aesthetic materials [29]. Choosing the optimal restorative solution for posterior teeth might be difficult these days due to the abundance of minimally invasive restorations available.

Coronal fractures (68%) were the most frequent issue with post-endodontic restorations, and the remaining tooth structure (87%) had the greatest influence in selecting the restoration patterns. Teeth treated endodontically that have only one occlusal access cavity or that have lost one marginal ridge and still have axial walls that are more than two millimeters thick are classified as minimally destructed teeth. It is proposed that coverage restorations cuspal are not recommended in these kinds of instances. This idea aligns with the findings of the Dammaschke et al. study, which demonstrated that adhesive composite resins could be an efficient restoration for endodontically treated teeth with three axial walls. Mesio-occlusal or distoocclusal cavities with an axial wall thickness of less than 2 mm, or mesio-occluso-distal cavities, are teeth that have undergone moderately destructive endodontic treatment. In this group, cuspal coverage would be advantageous for clinical success.Severe tooth destruction is defined as a loss of tooth structure greater than that of a MOD cavity. Cuspal coverage restorations with intraradicular retention would be beneficial for the long-term prognosis of such instances [28].

This review design could be considered a limitation as it depends primarily on the individual opinions of dental practitioners, which offer minimal in terms of evidence.

9. CONCLUSION

It is clear that the predictability of endodontic treatment for teeth with structural compromises is greatly enhanced by preendodontic restoration, and doctors have a wide range of methods at their disposal. A particularly promising treatment option for teeth that have had endodontic treatment is bonded minimally invasive bonded ceramic restorations, which have evolved with post endodontic restorations. In addition to being aesthetically pleasing, it permits the preservation of tooth structure and is appropriate for the idea of bio-integration and minimally invasive dentistry.

CONSENT AND ETHICAL APPROVAL

It is not applicable.

COMPETING INTERESTS

Authors have declared that no competing interests exist.

REFERENCES

- European society of endodontology. Quality guidelines for endodontic treatment: Consensus report of the european society of endodontology. Int Endod J. 2006;39:921–930.
- Gavriil D, Kakka A, Myers P, O' Connor CJ. Pre-endodontic restoration of structurally compromised teeth: current concepts. British Dental Journal. 2021;231(6):343-9.
- 3. Helina Gorfil C, Slutzkv Ι. Н. Kopolovic K, Zalkind M, et al. Endodontic failure caused by inadequate restorative procedures: Review and treatment recommendations. Prosthet .1 Dent. 2002;87(6):674-678.
- 4. Tanikonda R. Canal projection using guttapercha points: A novel technique for preendodontic buildup of grossly destructed tooth. J Conserv Dent. 2016;19:194–197.
- Rao S, Ballal NV. Endodontic buildups A case series. J Dentists. 2017;5:6–12.
- Naoum HJ, Chandler NP. Temporization for endodontics. Int Endod J. 2002;35:964–978.
- ElAyouti A, Serry MI, Geis-Gerstorfer J, Löst C. Infuence of cusp coverage on the fracture resistance of premolars with endodontic access cavities. Int Endod J. 2011;44: 543–549.

- 8. Gingell JC, Zeller GG, Whitaker GC. Potential hazards of copper band utilization: Two case reports. Gen Dent 1982;30:500.
- Brady WF. Composite resin interim restorations for broken-down nonvital posterior teeth. J Am Dent Assoc. 1983;106:462–466.
- 10. Pane ES, Palamara JE, Messer HH. Stainless steel bands in endodontics: Efects on cuspal fexure and fracture resistance. Int Endod J. 2002;35:467–471.
- Frota MMA, Carneiro LV, Frota LMA, Cruz SML, Vasconcelos BC: Análise da organização dos níveis de atenção em saúde bucal e a sua influência no sucesso da terapia endodôntica. Dent Press Endod. 2017;7:43-9.
- Spielman H, Schaffer SB, Cohen MG, et al. Restorative outcomes for endodontically treated teeth in the practitioners engaged in applied research and learning network. J Am Dent Assoc. 2012;143:746-55. DOI: 10.14219/jada.archive.2012.0262
- 13. Magne P, Spreafco RC. Deep margin elevation: A paradigm shift. Am J Esthet Dent. 2012;2:86–96.
- 14. Heydrich RW. Pre-endodontic treatment restorations. A modification of the 'donut' technique. J Am Dent Assoc. 2005;136:641–642.
- Frese C, Wolf D, Staehle HJ. Proximal box elevation with resin composite and the dogma of biological width: clinical R2technique and critical review. Oper Dent. 2014;39:22–31.
- Bhomavat AS, Manjunatha RK, Rao RN, Kidiyoor KH. Endodontic management of badly broken down teeth using the canal projection system: Two case reports. Int Endod J. 2009;42:76–83.
- 17. Mavrogiannis M, Ellis JS, Seymour RA, Thomason JM. The efcacy of three diferent surgical techniques in the management of drug-induced gingival overgrowth. J Clin Periodontol. 2006;33: 677–682.
- Padbury Jr A, Eber R, Wang HL. Interactions between the gingiva and the margin of restorations. J Clin Periodontol. 2003;30:379–385.
- 19. Das B, Muthu MS. Surgical extrusion as a treatment option for crown-root fracture in permanent anterior teeth: A systematic review. Dent Traumatol. 2013;29:423–431.
- 20. Elkhadem A, Mickan S, Richards D. Adverse events of surgical extrusion in treatment for crown-root and cervical root fractures: A systematic review of case

series/reports. Dent Traumatol. 2014;30:1-14.

- Dietrich T, Krug R, Krastl G, Tomson PL. Restoring the unrestorable! Developing coronal tooth tissue with a minimally invasive surgical extrusion technique. Br Dent J. 2019;226:789–793.
- 22. Yoldas O, Akova T, Uysal H. An experimental analysis of stresses in simulated flared root canals subjected to various post-core applications. J Oral Rehabil.2005;32(6):427-43.
- 23. Assif D, Gorfil C. Biomechanical considerations in restoring endodontically treated teeth. The Journal of Prosthetic Dentistry. 1994;71(6):565-7.
- 24. Kalra H, Sukhija H, Roy Rassawet R, Rani V: A review on post and core. Sch J Dent Sci. 2020; 7:51-6.

DOI: 10.36347/sjds.2020.v07i03.002

 Nokar S, Bahrami M, Mostafavi AS: Comparative evaluation of the effect of different post and core materials on stress distribution in radicular dentin by threedimensional finite element analysis. J Dent (Tehran). 2018;15:69-78.

- Zou Y, Zhan D, Xiang J, Li L. Clinical research on restorations using CAD/Camfabricated monolithic zirconia endocrowns and post and core crowns after up to 5 years. Int J Comput Dent. 2022;25:287–94. DOI: 10.3290/j.ijcd.b2599661
- Tribst JPM, Lo Giudice R, Dos Santos AFC, Borges ALS, Silva-Concílio LR, Amaral M, Lo Giudice G. Lithium disilicate ceramic endocrown biomechanical response according to different pulp chamber extension angles and fifilling materials. Materials (Basel). 2021;9:1307. DOI: 10.3390/ma14051307
- 28. Hussain Mookhtiar DV, Khan M, Ghunawat D, Soni P, Attarwala T, Shakil Z. Recent trends in post endodontic restorations: A comprehensive case series; 2022.
- 29. Pantaleón DS, Morrow BR, Cagna DR, Pameijer CH, Garcia-Godoy F. Influence of remaining coronal tooth structure on fracture resistance and failure mode of restored endodontically treated maxillary incisors. The Journal of prosthetic dentistry. 2018;119(3):390-6.

© 2024 Prasad and Aishwarya; This is an Open Access article distributed under the terms of the Creative Commons Attribution License (http://creativecommons.org/licenses/by/4.0), which permits unrestricted use, distribution, and reproduction in any medium, provided the original work is properly cited.

Peer-review history: The peer review history for this paper can be accessed here: https://www.sdiarticle5.com/review-history/112274