

International Neuropsychiatric Disease Journal

12(2): 1-5, 2018; Article no.INDJ.47100 ISSN: 2321-7235, NLM ID: 101632319

Primary Malignant Melanoma of Brainstem Medulla Mimicking as Cavernoma – Case Report

Adnan Naeem^{1*} and Fatima Mubarak¹

¹Aga Khan University Hospital, Karachi, National Stadium Road 74800 Karachi, Pakistan.

Authors' contributions

This work was carried out in collaboration between both authors. Both authors read and approved the final manuscript.

Article Information

DOI: 10.9734/INDJ/2018/v12i230092 <u>Editor(s):</u> (1) Dr. Pasquale Striano, Pediatric Neurology and Muscular Diseases Unit DINOGMI-Department of Neurosciences, Rehabilitation, Ophtalmology, Genetics, Maternal and Child Health, University of Genoa, "G. Gaslini" Institute, Genova, Italy. <u>Reviewers:</u> (1) Slaven Pikija, Paracelsus Medical University, Salzburg, Austria. (2) Manas Bajpai, NIMS Dental College, India. (3) Fernando Gustavo Stelzer, Universidade Federal de Ciências da Saúde de Porto Alegre, Brazil. Complete Peer review History: <u>http://www.sdiarticle3.com/review-history/47100</u>

Case Study

Received 11 November 2018 Accepted 28 January 2019 Published 18 February 2019

ABSTRACT

Aim of this case report is to present a rare case of primary malignant melanoma of brain stem at the region of medulla oblongata mimicking as cavernoma. 40-year-old male presented with vertigo, headache, dizziness for 1 month. MRI showed pear shaped T1 hyperintense lesion at medulla oblongata and predominantly hypointense on T2 with focal area of hemorrhage. Lesion showed diffuse enhancement on postcontrast images. On plain CT lesion was Hyperdense. It was initially reported as Cavernoma. Surgical excision of lesion was done with per-op findings of solid, dark maroon colored lesion with hemorrhage. Histopathology showed neoplastic lesion with abundant melanin pigment deposition. The lesion was finally diagnosed as Malignant neoplasm with features favoring Malignant Melanoma.

Keywords: Malignant melanoma; Cavernoma; neoplastic lesion; melanin.

ACRONYMS

CT = Computed Tomography, MRI = Magnetic Resonance Imaging, CNS = Central Nervous System, HMB = Human Melanoma Black.

*Corresponding author: E-mail: adnan.naeem@aku.edu, dradnannaeemk@gmail.com;

1. INTRODUCTION

Primary malignant melanoma of central nervous system is very rare and accounts for 0.07% of all brain tumors [1]. It has very low incidence, estimated at 0.9 per 10 million inhabitants [2]. CNS melanoma Primarv arises from melanocytes which have been developed from melanoblasts in the neural crest. Melanoma of brainstem is difficult to diagnose and distinguish from cavernoma radiographically. Clinical picture is same but treatment and clinical management of these two diseases differ significantly. We report the case of malignant melanoma mimicking as craniocervical junction cavernoma.

2. CASE REPORT

40 Years old male with no known comorbid presented with complain of vertigo, dizziness and headache for 1 month. On CNS Examination: GCS 15/15, with no neurological deficit. Rest of the clinical examination was unremarkable and routine laboratory tests were normal.

CT and MRI scan of brain with contrast were performed. On plain CT there was pear shaped hyperdense lesion at medulla oblongata of brainstem. Focal area of increased hyperdensity was seen in left posterolateral aspect of the lesion suggestive of focal hemorrhage. On MRI, the lesion was hyperintense on T1weighted images and predominantly hypointense with mottled hyperintensity on T2-weighted images. No diffusion restriction is seen. Areas of susceptibility dropout were noted along the left posterolateral aspect of the lesion representing showed hemorrhage. Lesion diffuse enhancement images. on postcontrast Appearance of lesion raised the possibility of craniocervical cavernoma with focal hemorrhage.

Patient was then admitted for elective surgery after 1-week and neuronavigation guided Craniotomy, Excision of SOL and Lumbar drain placement was done. Per-op findings were of a solid, non-suctionable dark maroon colored lesion with hemorrhage. Obtained specimen was sent for histopathology.

Post-op the patient remained vitally and hemodynamically stable. He was first shifted to Special care and then to regular bed, he was slowly progressed to regular diet and he was also ambulated which he tolerated well. After that the patient is stable enough to be discharged home.

Histopathology revealed multiple fragments of a neoplastic lesion infiltrating into the glial tissue. The lesion was arranged in nests of epithelioid neoplastic cells with abundant melanin pigment

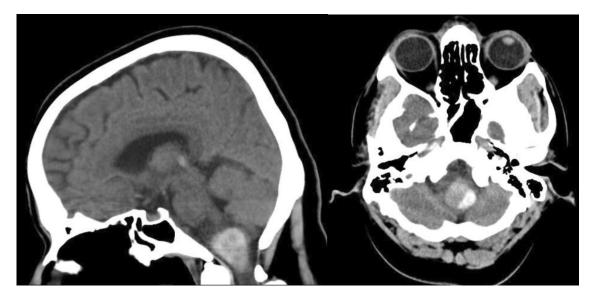

Fig. 1. A. Coronal and B. sagittal non-contrast CT images shows well-defined hyperdense lesion in medulla and craniocervical junction with Focal area of increased hyperdensity in left posterolateral aspect of the lesion suggestive of focal hemorrhage

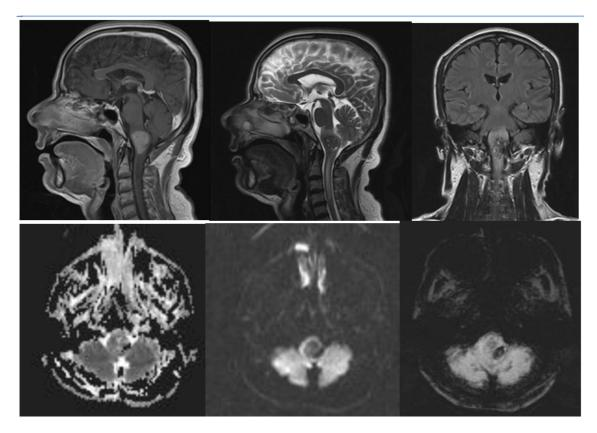

Fig. 2. MRI images shows hyperintense lesion at brainstem medulla on T1 (A) which is hypointense on T2 with mottled hyperintensity. No diffusion restriction is seen in lesion. Areas of susceptibility dropout was noted along the left posterolateral aspect of the lesion representing hemorrhage

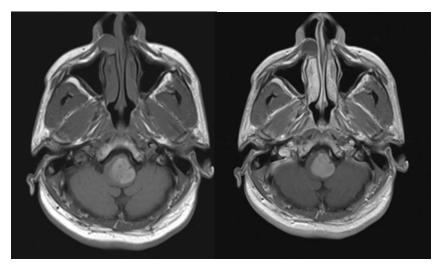

Fig. 3. Axial T1 pre and post contrast images diffuse shows post contrast enhancement of the lesion

deposition. These neoplastic cells had abundant amount of eosinophilic cytoplasm. The nuclei were oval, moderately pleomorphic, vesicular with pseudo-inclusions and prominent nucleoli. Increased mitotic activity was appreciated in these neoplastic cells. Immunohistochemical stains were performed which show the following reactivity pattern:

S100 Positive, HMB-45 Positive, Melan-A Positive, Mib-1 (Ki-67) High (approximately 15%).

Based on above histopathologic features, lesion was diagnosed as Malignant neoplasm with features favoring Malignant Melanoma.

Since finding for melanoma other than this lesion was negative in the whole body, it was labelled as primary malignant melanoma.

3. DISCUSSION

The most frequent occurrence of melanoma in the central nervous system (CNS) is through metastasis [3]. Primary melanocytic tumors of the CNS, are much rare and should only be considered primary after a thorough evaluation with absence of cutaneous, mucosal (GI) and retinal disease [4]. Up to 20% of melanoma patients with CNS involvement also have brainstem involvement [5]. Metastatic melanoma has a median survival of 113 days [4].

Treatment options for CNS malignant melanoma includes surgery, chemotherapy, radiotherapy and immunotherapy however no standard therapy is present due to poor prognosis [6].

Obtaining the correct diagnosis remains the foremost challenge for brainstem melanomas that can be mistaken for brainstem cavernomas when the lesion is associated with hemorrhage.

Melanomas are typically hyperintense on T1 and hypointense on T2 weighted imaging, however it is not always necessary, T1 hyperintensity of melanoma depends upon the amount of melanin in the lesion [7,5], if lesion low melanin amount, it will be hypointense on T1. Post contrast imaging shows contrast enhancement within the lesion. T1-weighted, T2-weighted, and T2* or susceptibility-weighted sequences are used to assess hemorrhage [8].

In case of cavernoma usually there is subacute hemorrhage with degraded blood products within the lesion producing a halo of signal hyperintensity around the lesion on T1-weighted images, a useful finding for differentiating cavernous malformations from melanoma [9]. But still recent hemorrhage from a cavernoma may be indistinguishable from other acute or early subacute hemorrhagic lesion making the diagnosis challenging.

The final diagnosis is made after histopathologic examination. Histopathologic features of malignant melanoma includes nests of epithelioid neoplastic cells with abundant melanin pigment deposition. Neoplastic features includes hypercellular sheets or nests of spindled or epithelioid cells, significant pleomorphism, atypical mitoses, invasion of adjacent structures, prominent nucleoli [10].

In addition to histology, the presence of positive S100 and HMB-45 are confirmatory features of malignant melanoma on immunohistochemical staining [11].

Based on histopathology, melanocytoma is considered in differential diagnosis since it also shows melanin pigmentation but it usually do not invade adjacent structures and contains nests of relatively uniform cells with bland, oval nuclei with eosinophilic nucleoli.

4. CONCLUSION

Awareness of the unusual presence of melanoma within the brain stem is important and the possibility of presence of Malignant melanoma must be considered when above described MR images depicted. The final diagnosis, however, is based on the results of pathologic examination.

CONSENT

As per international standard or university standard written patient consent has been collected and preserved by the author(s).

ETHICAL APPROVAL

Exemption for ethical approval regarding this case report has been obtained from ethical review committee of Aga khan university hospital after thorough review.

COMPETING INTERESTS

Authors have declared that no competing interests exist.

REFERENCES

1. Suzuki T, Yasumoto Y, Kumami K, Matsumura K, Kumami M, Mochizuki M, Suzuki H, Kojima H. Primary pineal melanocytic tumor. Case report. J Neurosurg. 2001;94(3):523–527.

- Bhandari L, Alapatt J, Govindan A, Sreekumar T. Primary cerebellopontine angle melanoma: A case report and review. Turk Neurosurg. 2012;22:469-74.
- Amer MH, Al Sarraf M, Baker LH, Vaitkevicius VK. Malignant melanoma and central nervous system metastases: Incidence, diagnosis, treatment and survival. Cancer. 1978;42(2):660–8.
- 4. Farrokh D, Fransen P, Faverly D. MR findings of a primary intramedullary malignant melanoma: Case report and literature review. AJNR Am J Neuroradiol. 2011;22:1864–6.
- de la Monte SM, Moore GW, Hutchins GM. Patterned distribution of metastases from malignant melanoma in humans. Cancer Res. 1983;43(7):3427–33.
- Baena RR, Gaetani P, Danova M, Bosi F, Zappoli F. Primary solitary intracranial melanoma: Case report and review of the

literature. World Neurosurgery. 1992;38(1): 26-37.

- Greco Crasto S, Soffietti R, Bradac GB, Boldorini R. Primitive cerebral melanoma: Case report and review of the literature. Surg Neurol. 2001;55(3):163–168.
- Kidwell CS, Wintermark M. Imaging of intracranial hemorrhage. Lancet Neurol. 2008;7:256–67.
- Yun TJ, Na DG, Kwon BJ, et al. A T1 hyperintense perilesional signal aids in the differentiation of a cavernous angioma from other hemorrhagic masses. AJNR Am J Neuroradiol. 2008;29(3):494–500.
- Brat DJ, Giannini C, Scheithauer BW, Burger PC. Primary melanocytic neoplasms of the central nervous system. The American Journal of Surgical Pathology. 1999;23(7):745.
- Sahm F, Reuss DE, Giannini C. WHO 2016 classification: Changes and advancements in the diagnosis of miscellaneous primary CNS tumours. Neuropathology and Applied Neurobiology. 2018;44(2):163-71.

© 2018 Naeem and Mubarak; This is an Open Access article distributed under the terms of the Creative Commons Attribution License (http://creativecommons.org/licenses/by/4.0), which permits unrestricted use, distribution, and reproduction in any medium, provided the original work is properly cited.

> Peer-review history: The peer review history for this paper can be accessed here: http://www.sdiarticle3.com/review-history/47100